

Skin Histology Lecture/Lab

Thick, Cornified Skin

Thin skin (scalp)

Epidermis - Thick Skin

Wheater 9.2



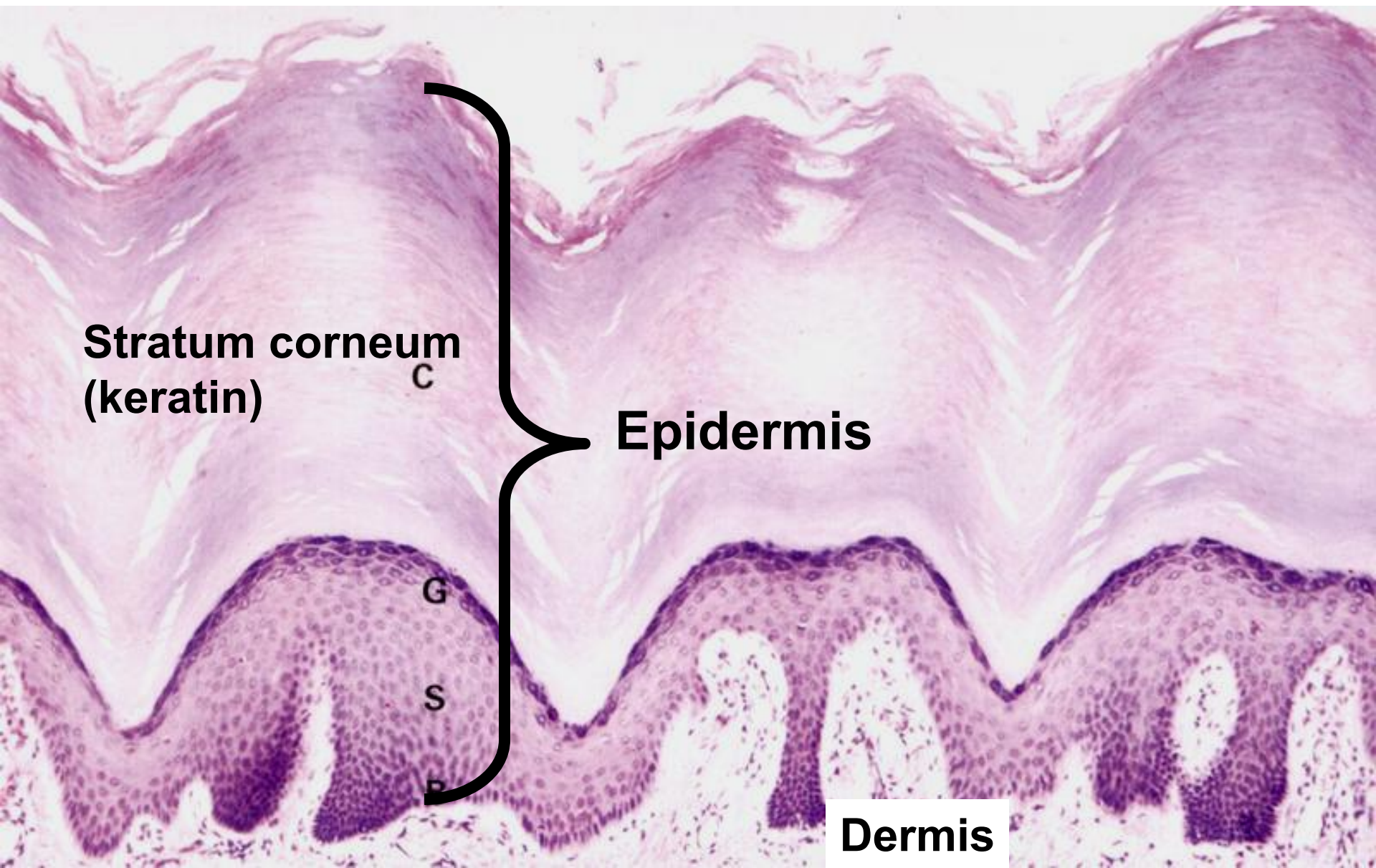

**Stratum corneum
(keratin)**

C

Epidermis

G

S

P

Dermis



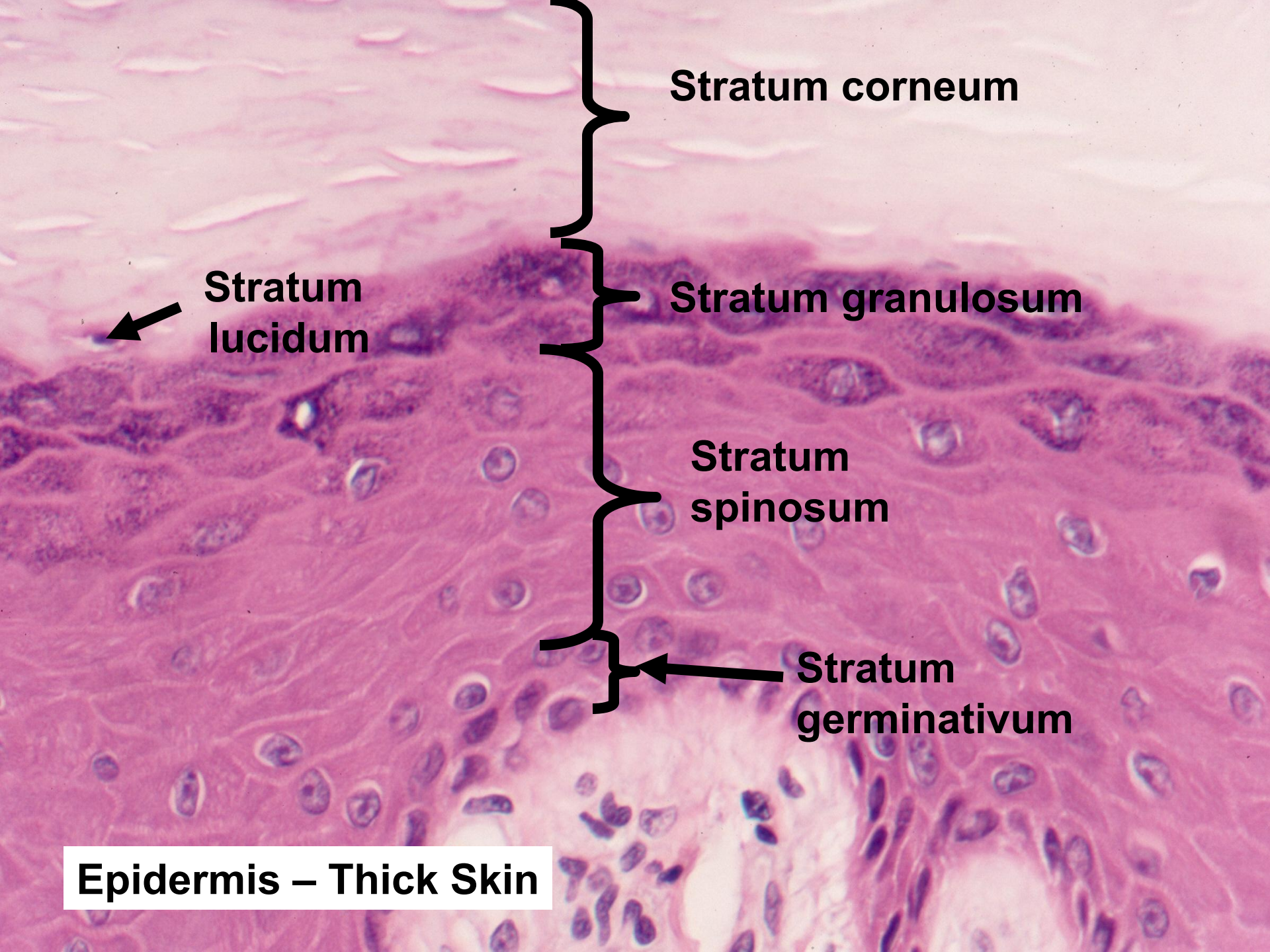

Stratum corneum

**Stratum
lucidum**

Stratum granulosum

**Stratum
spinosum**

**Stratum
germinativum**

Epidermis – Thick Skin

Melanocyte Among Basal Keratinocytes

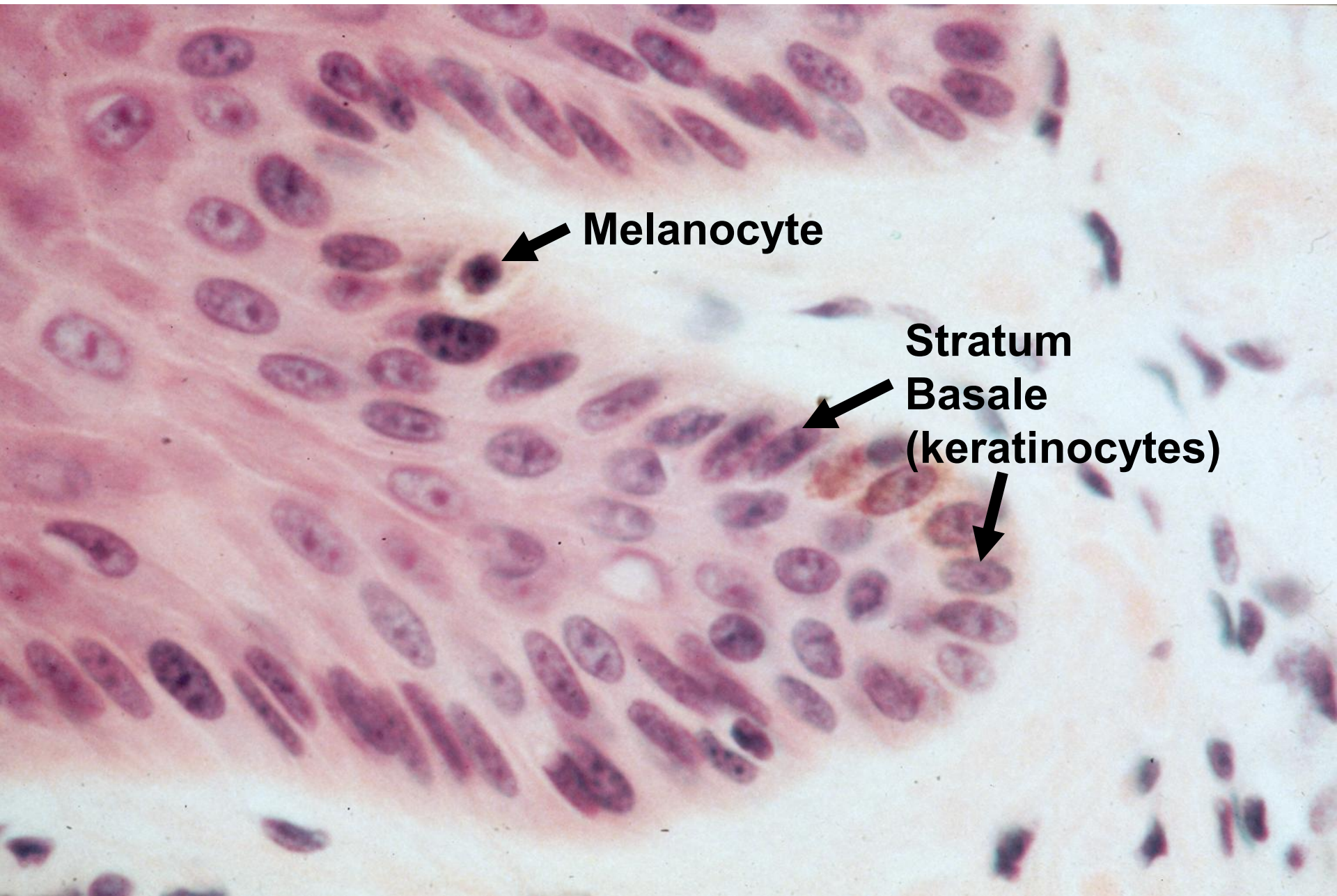

Thick Skin-Dermis

Papillary layer

Reticular layer





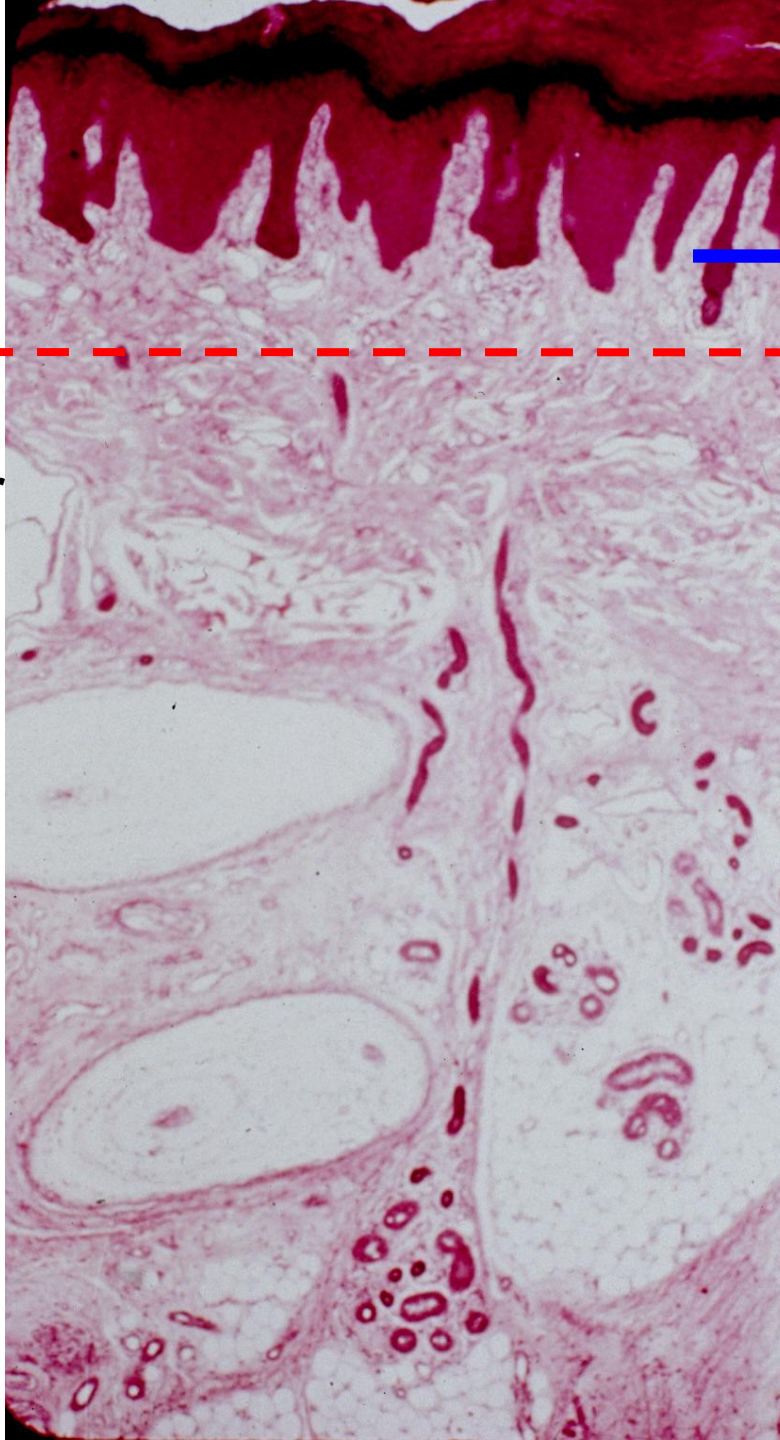

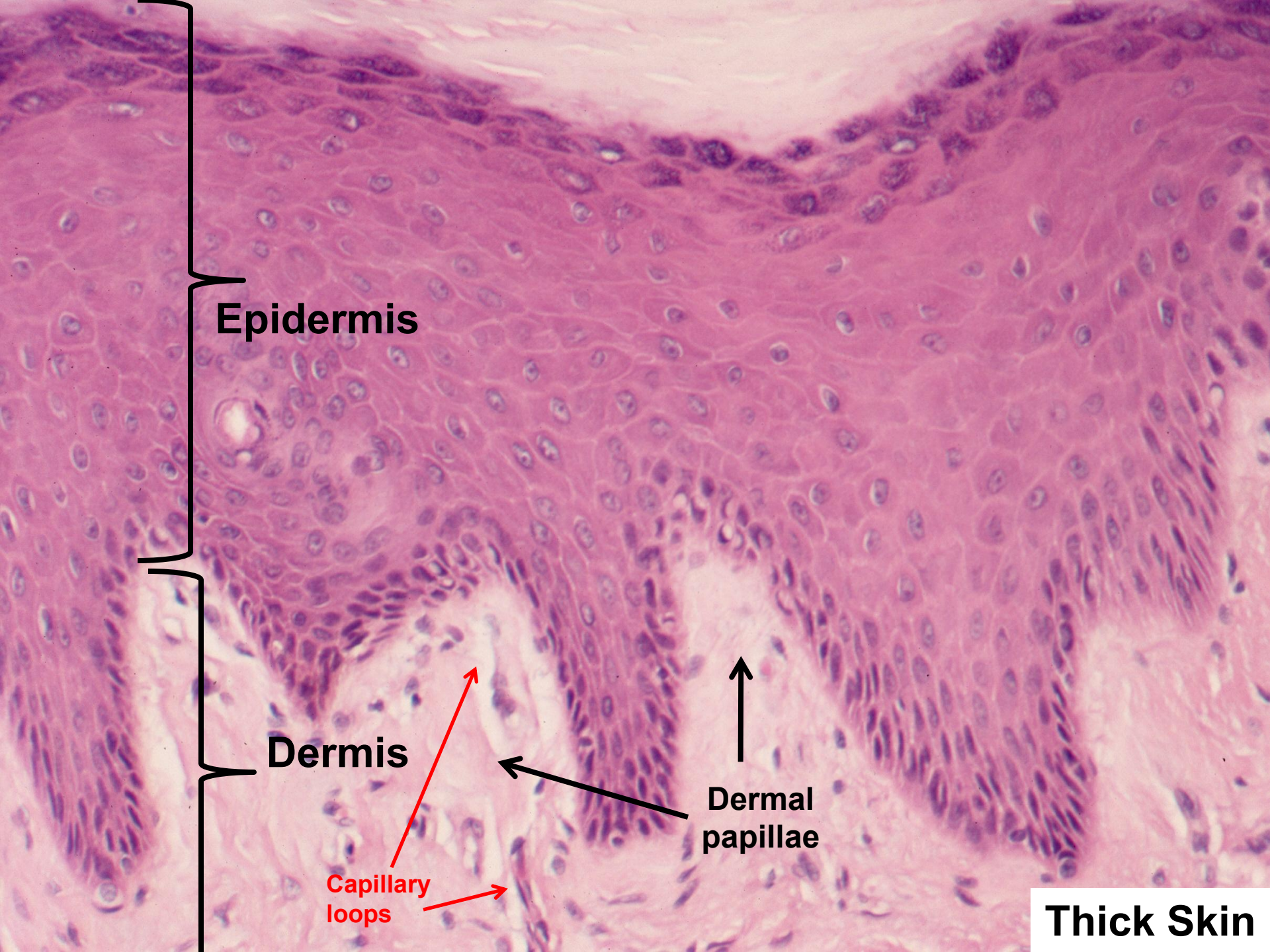

Epidermis

Dermis

**Dermal
papillae**

**Capillary
loops**

Thick Skin

Meissner's Corpuscle Wheater

Sensory touch
nerve receptors
found in dermal
papillae.
Look like mummies.

**LOOK FOR THESE
IN DEMO SLIDES !**



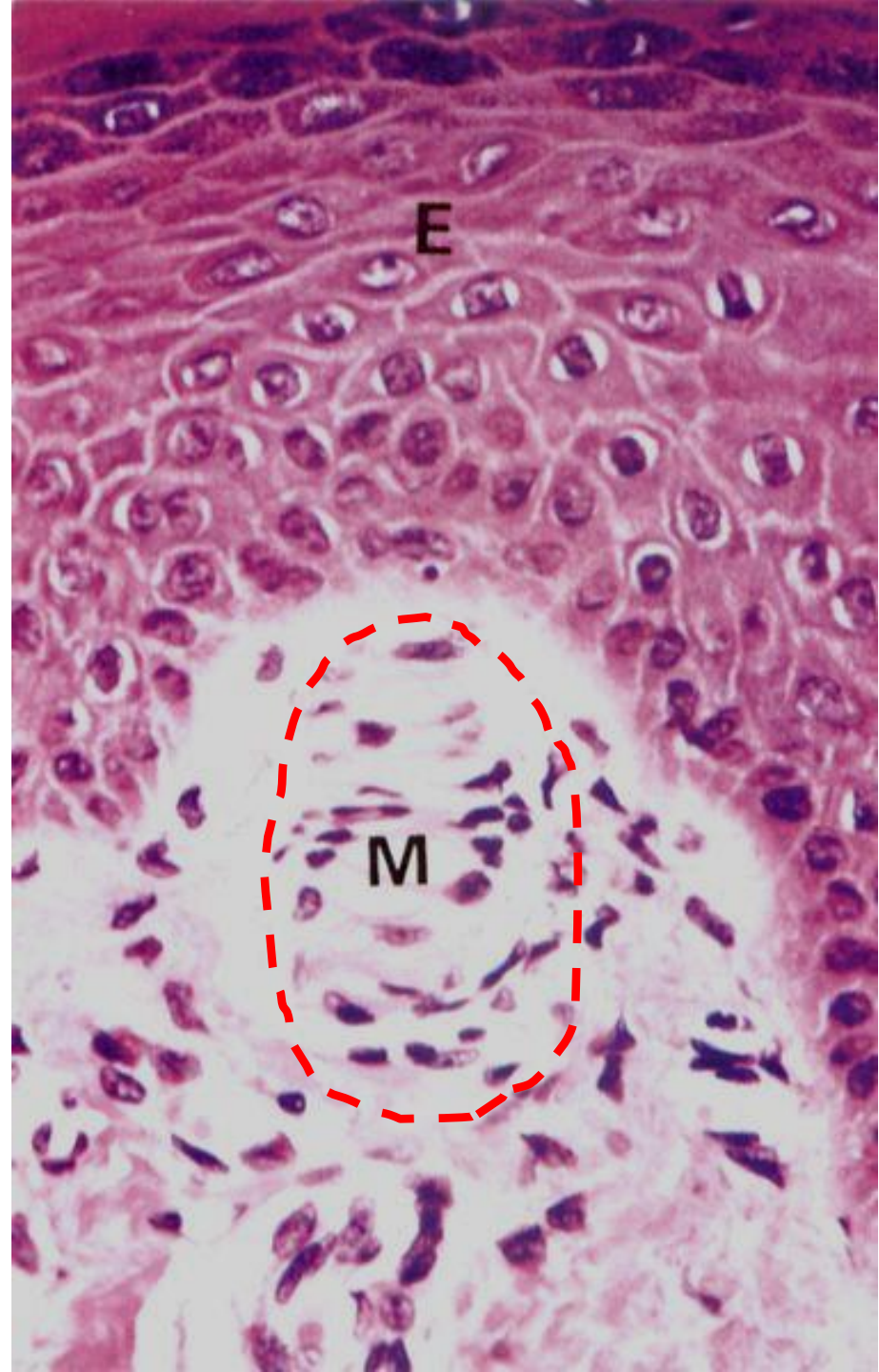

Thick Skin-Dermis

Papillary layer

Reticular layer



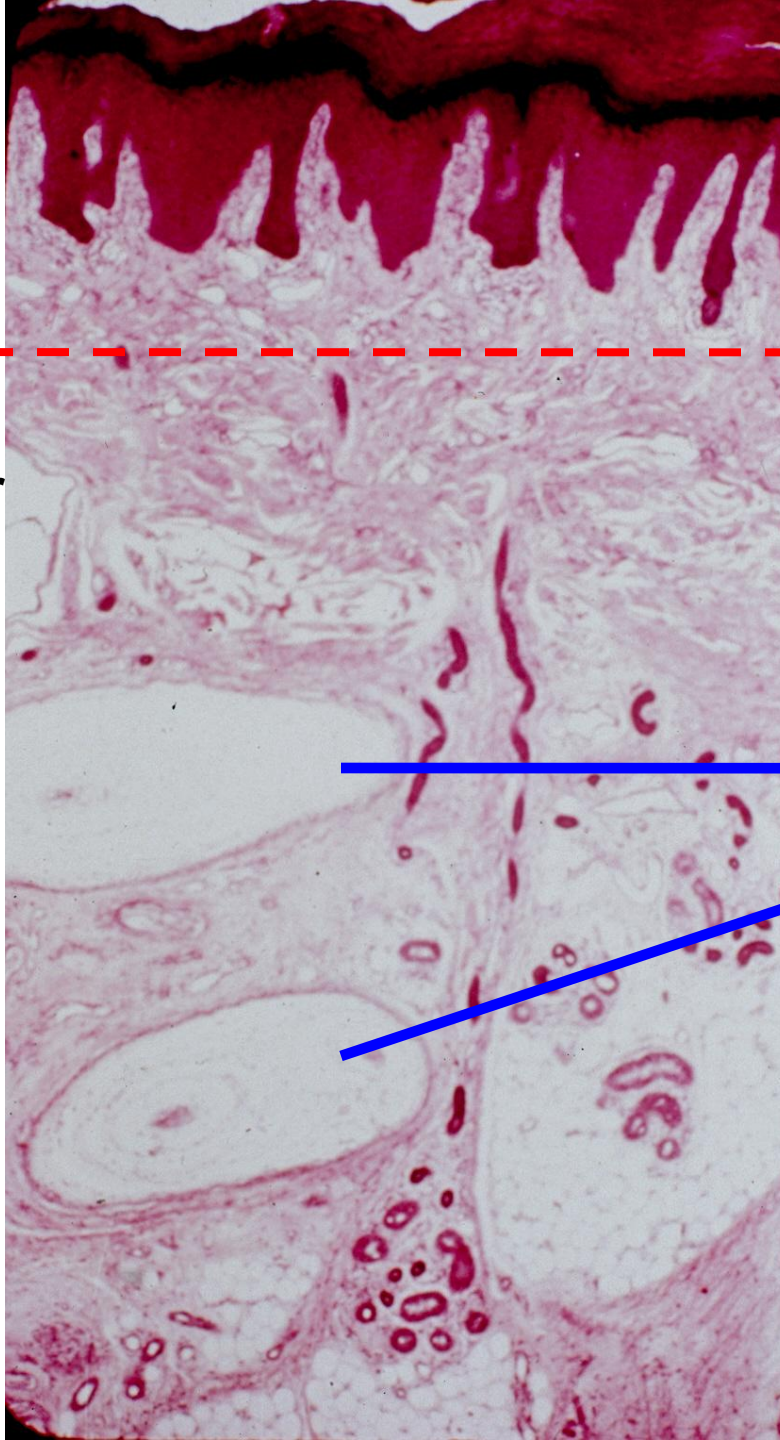

Pacinian Corpuscle

**Deep pressure
nerve receptors.
Found in deeper
dermis. Look like
onions.**

**BEST TO LOOK
IN DEMO
SLIDES!**



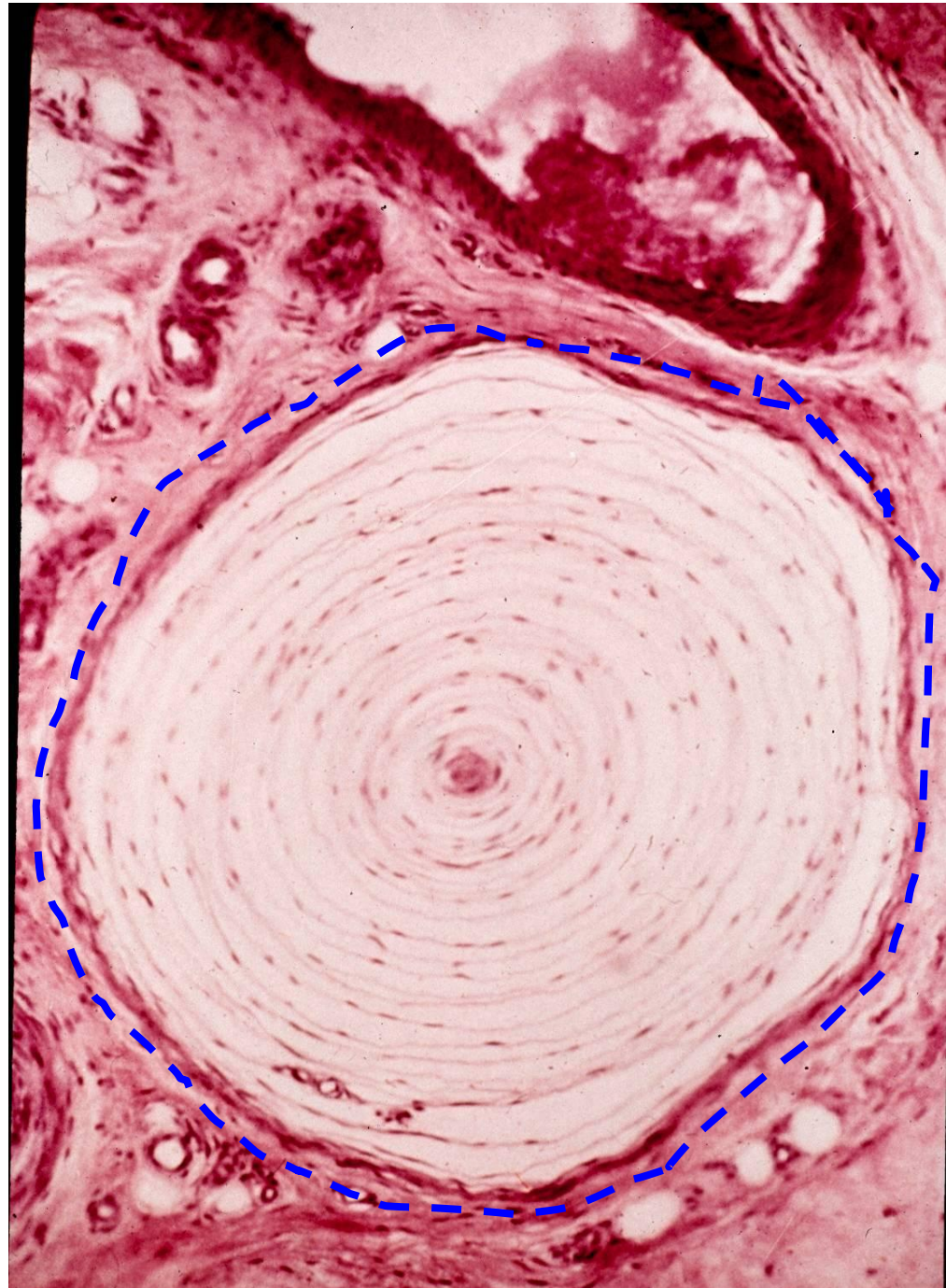

Thick Skin-Dermis

Papillary layer

Reticular layer



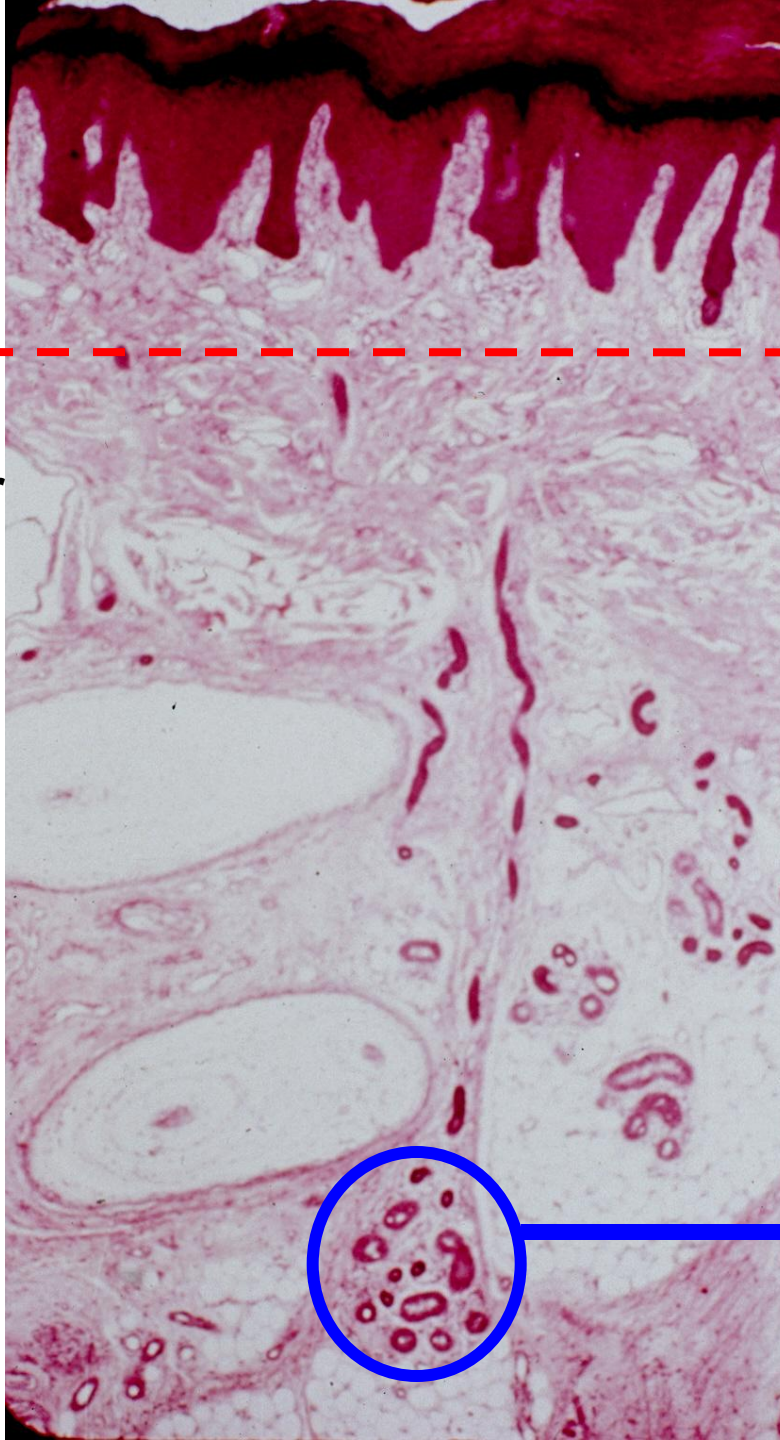

Sweat Gland/Ducts

SWEAT GLAND



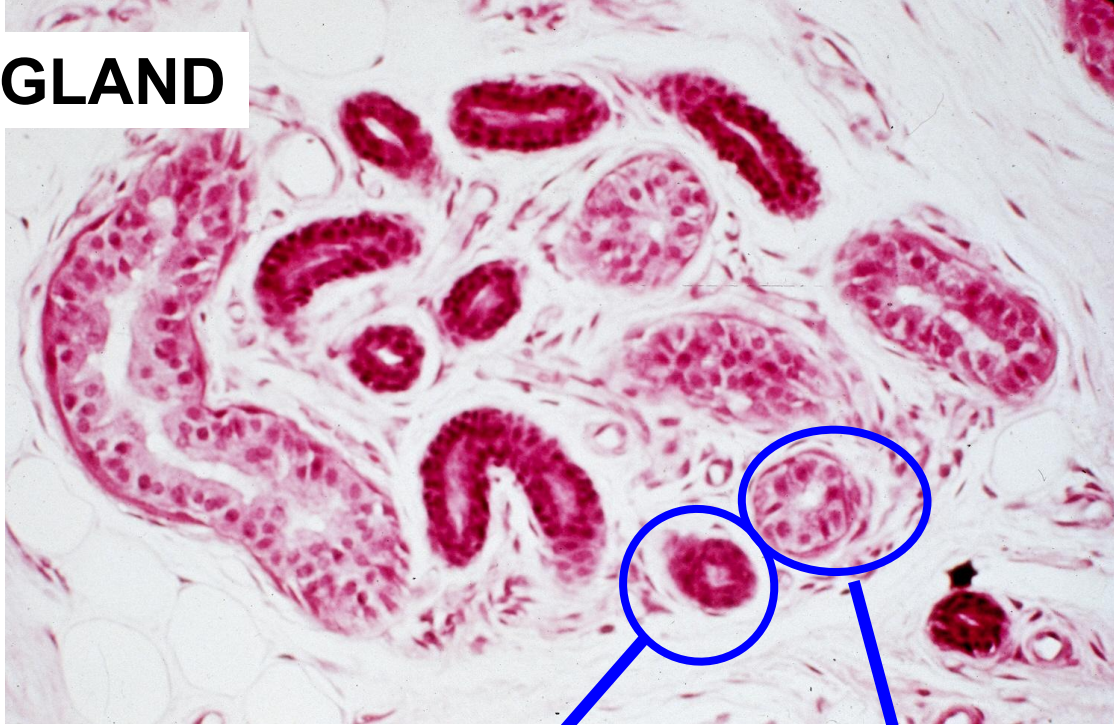

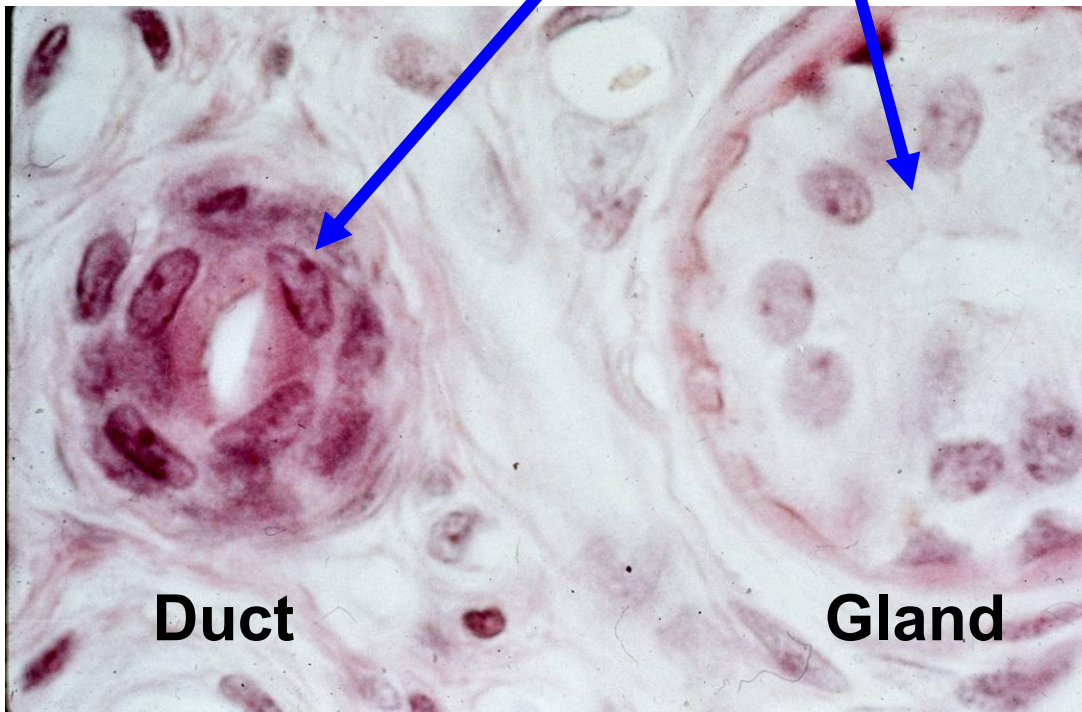

Duct

Gland

Thick Skin-Dermis

Papillary layer

Reticular layer





Sweat Gland/Ducts



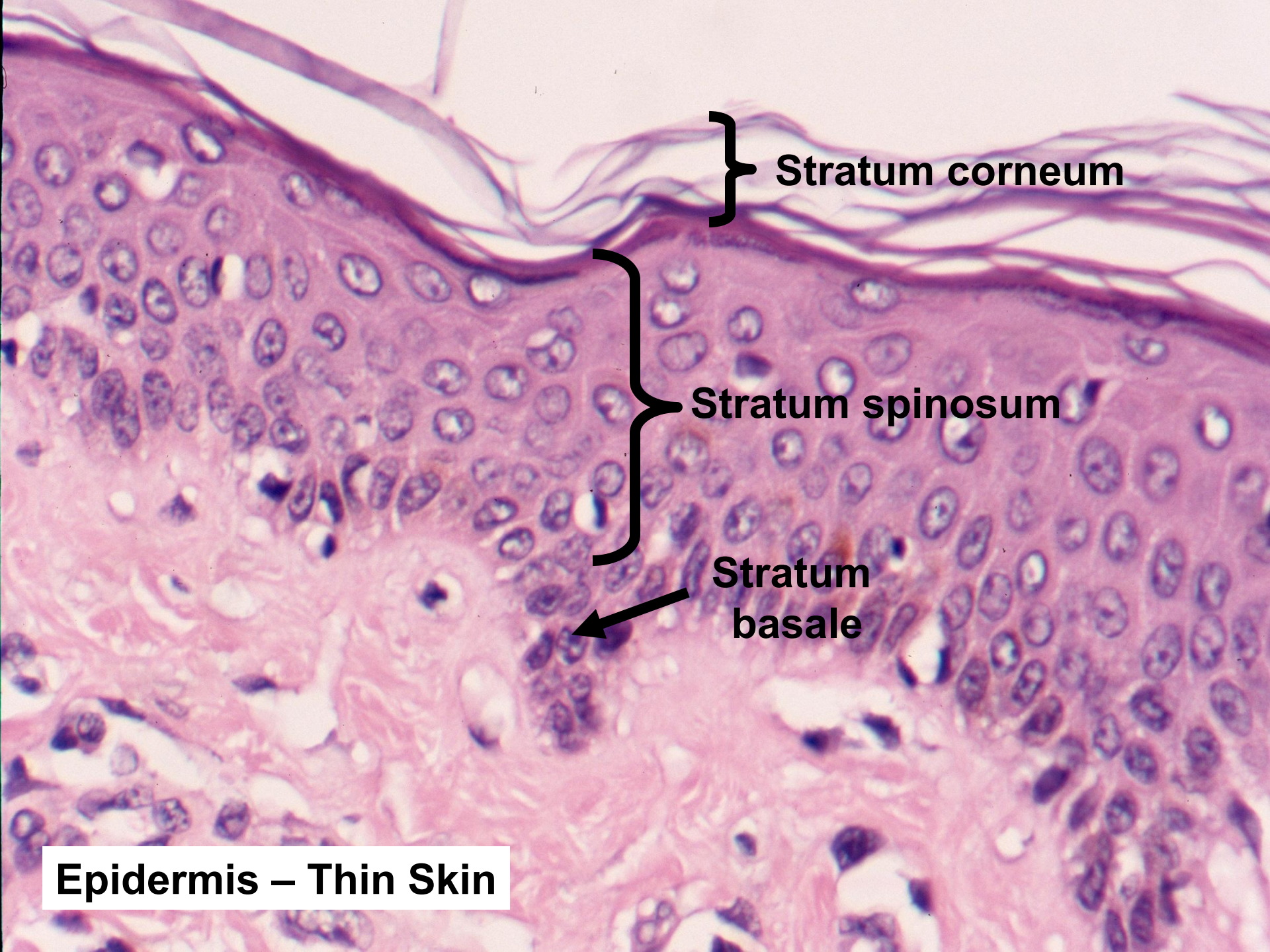

Stratum corneum

Stratum spinosum

**Stratum
basale**

Epidermis – Thin Skin

Pigmented Thin Skin





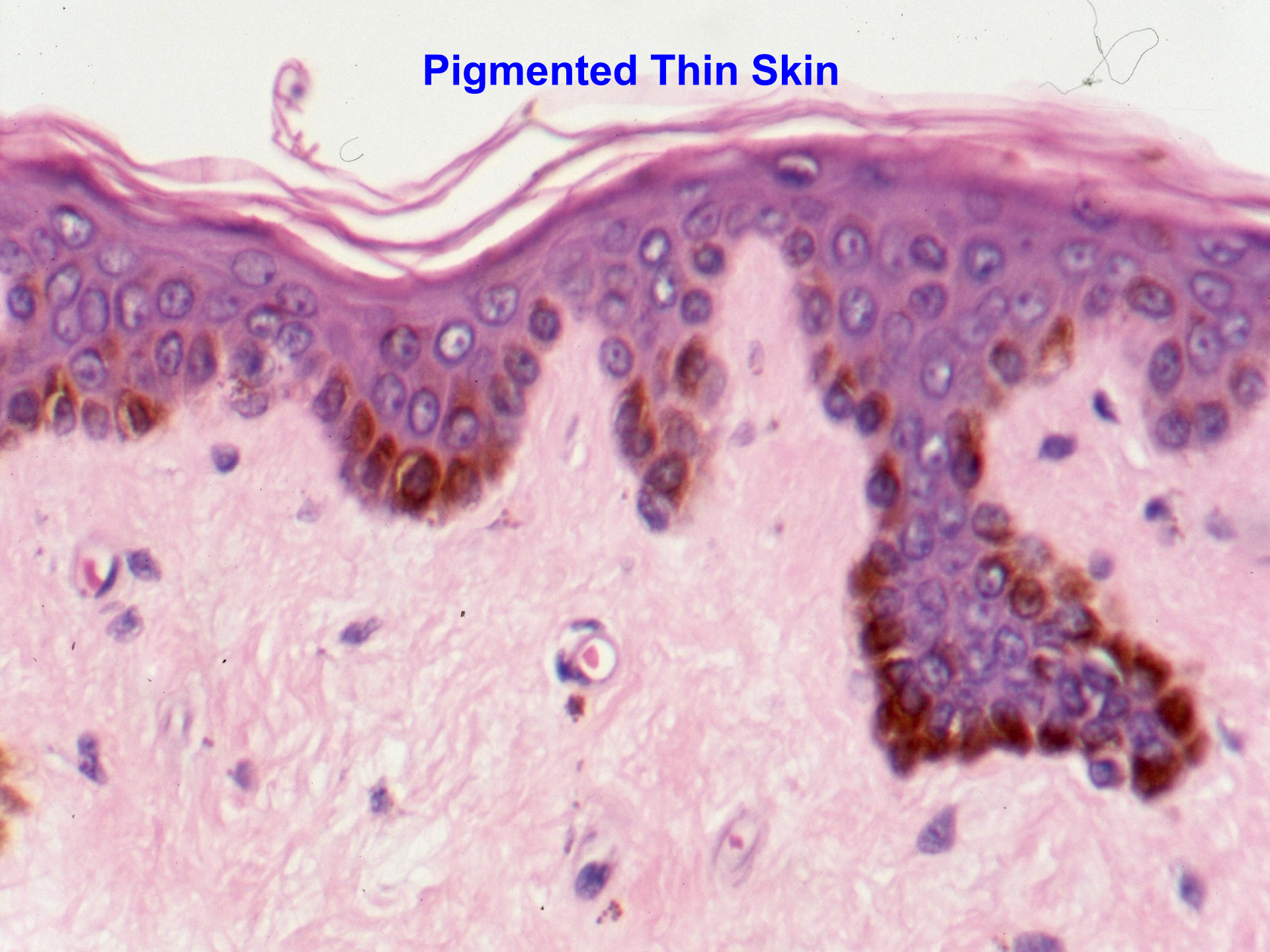

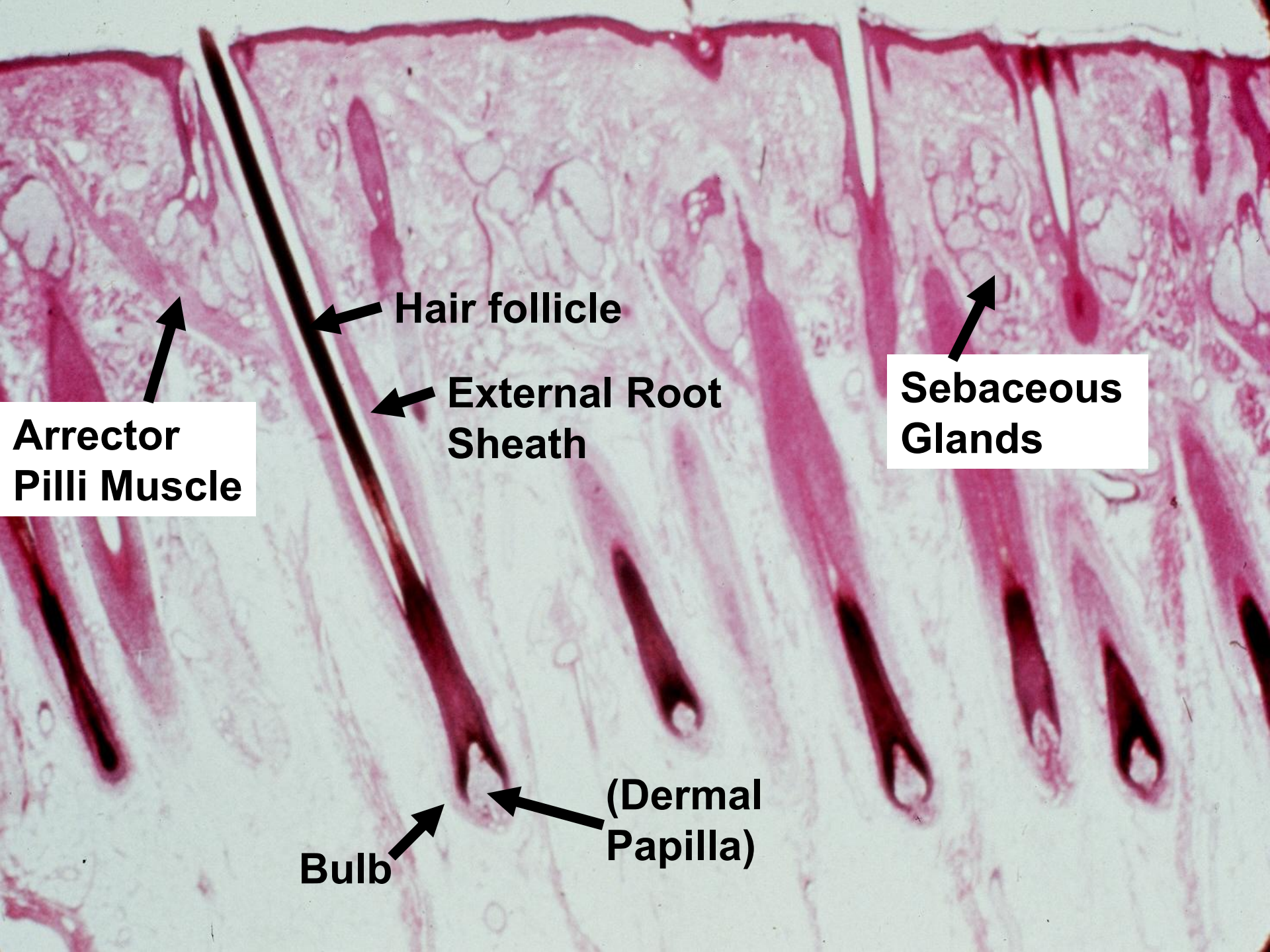

**Arrector
Pilli Muscle**

Hair follicle

**External Root
Sheath**

Bulb

**(Dermal
Papilla)**

**Sebaceous
Glands**

Hair Follicle Structure - Wheater





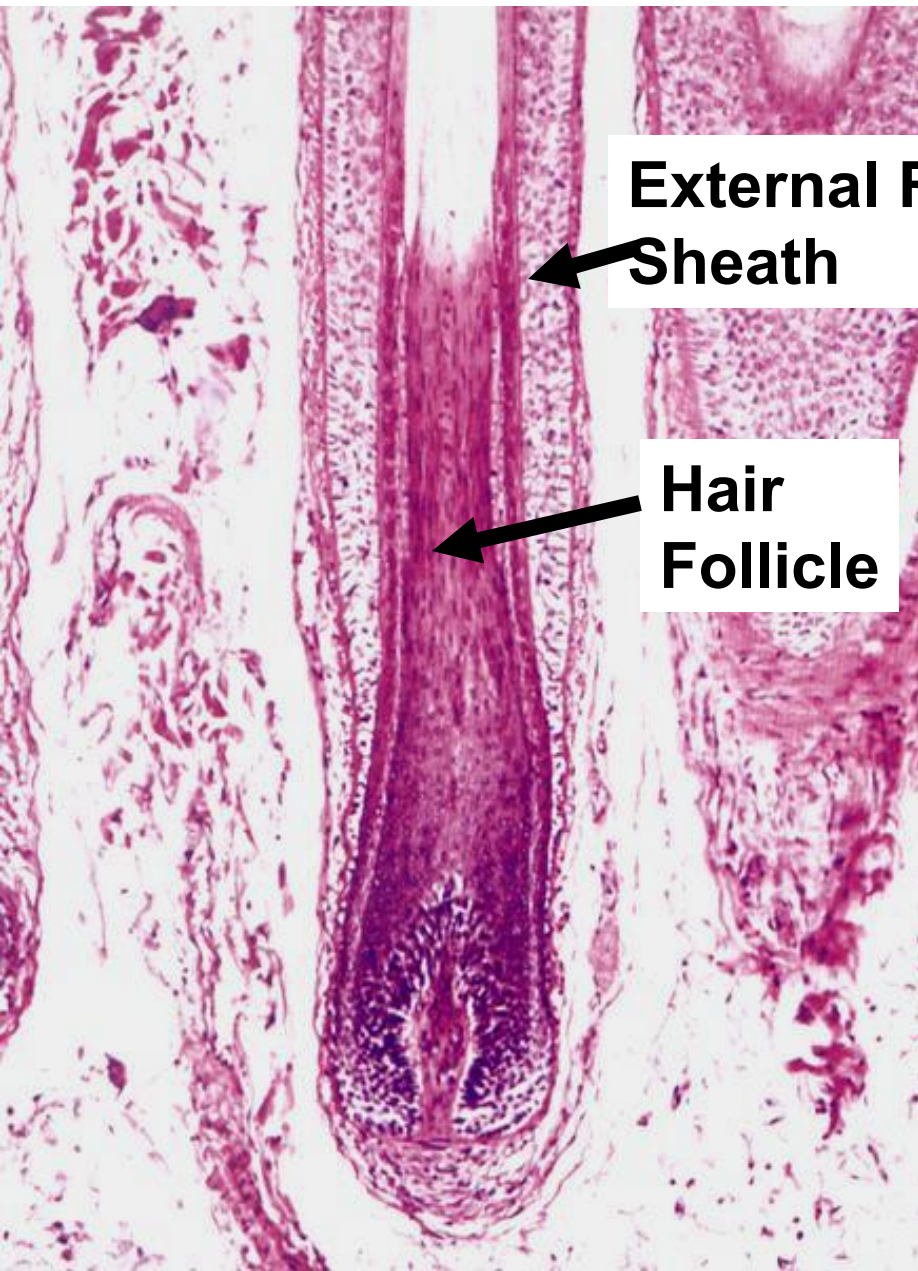

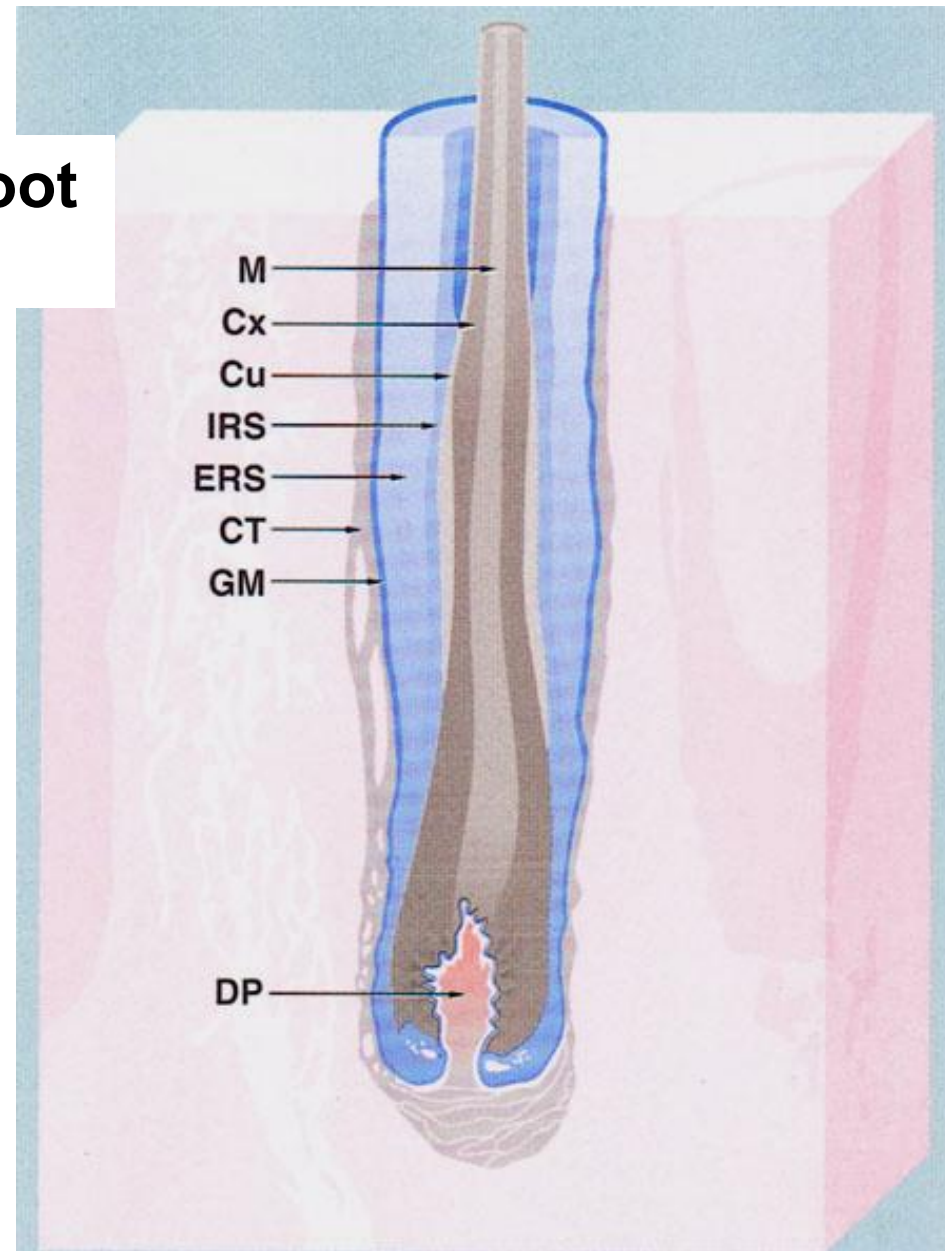



**Arrector
Pilli Muscle**

Hair follicle

**External Root
Sheath**

**Sebaceous
Glands**

Bulb

**(Dermal
Papilla)**

Hair Follicle c.s. - Wheater

